



PATIENT PRESENTING CLINICAL SIGNS

Archie Bazalyuk History: Acute onset hematemesis and diarrhea.

SPECIES Physical Examination: N/A.

Canine Urinalysis: N/A.

CBC: N/A.

BREED Serum Biochemistry: N/A.

Standard Schnauzer Radiographic Findings: N/A.

SEX

MN

AGE

11 years

WEIGHT

40 #

INTERPRETED BY

Remo Lobetti, BVSc,
MMedVet (Med), PhD,
Dipl. ECVIM

ULTRASONOGRAPHIC EXAMINATION OF THE ABDOMEN

Urinary System

Small urinary bladder with a normal appearance and thickness of the wall. Normal anechoic urine with no sediment or uroliths evident.

Normal trigone area, proximal urethra, and iliac blood vessels.

Normal iliac lymph nodes. Ureters not visualized.

Normal renal size (left 5.8 cm), echogenic appearance, cortico-medullary differentiation, pelvis, and capsule.

Reproductive System

Small hypoechogenic prostate.

Adrenal Glands

Normal shape, echogenic appearance, size, and position. Left 1.94 x 0.79 cm.

Spleen

Normal size and echogenic appearance. Smooth homogenous parenchyma, smooth curvi-linear capsule, and normal vasculature. No evidence of inflammatory, neoplastic, infarction, or infiltrative changes noted. Incidental myelolipoma.

Liver

Normal size, echogenic appearance, and portal markings. No nodules or masses evident. Full gall bladder containing normal anechoic bile. Normal thickness and appearance of the gall bladder wall. Normal bile duct.

Gastrointestinal

Normal appearance of the stomach, duodenum, ileo-cecal junction, and colon with no loss of layering, normal wall thickness and peristaltic activity, and no distension of the lumen. Fluid/gas-filled small intestinal loops but with no obvious signs of obstruction. Large amount of fecal material within the colon.

IMAGING PERFORMED BY

Dr Paul Kim

HOSPITAL NAME

Ridgefield Park Animal
Hospital

REFERRING VET

Dr Paul Kim

INVOICE

302684

DATE

12/22/21



PATIENT *Pancreas*

Archie Bazalyuk Normal size (left 0.6 cm) and echogenic appearance. Normal echogenic appearance of the mesentery and fat surrounding the pancreas.

SPECIES *Free Abdomen*

Canine No mesenteric lymphadenomegaly.
No ascites.

BREED

Standard Schnauzer

ULTRASONOGRAPHIC FINDINGS

Primary Findings:

- Enteropathy.

Secondary Findings:

- None.

SEX

MN

AGE

11 years

WEIGHT

40 #

INTERPRETATION OF THE FINDINGS & FURTHER RECOMMENDATIONS

The most likely etiology for the enteropathy would be acute non-specific enteritis (viral, bacterial, parasitic, dietary indiscretion, toxins).

INTERPRETED BY

Further assessment would be fecal analysis.

Remo Lobetti, BVSc,
MMedVet (Med), PhD,
Dipl. ECVIM

Specific therapy would be dependent on an etiological diagnosis. Symptomatic therapy would be fluid therapy as needed, intestinal diet, anti-emetics, course of fenbendazole and/or metronidazole, and enteric protectants/absorbents. A follow up ultrasound would be indicated if there is not a satisfactory improvement with symptomatic therapy.

IMAGING PERFORMED BY

Dr Paul Kim

HOSPITAL NAME

Ridgefield Park Animal
Hospital

REFERRING VET

Dr Paul Kim

INVOICE

302684

DATE

12/22/21



PATIENT IMAGES

Archie Bazalyuk **Small intestine**

SPECIES

Canine

BREED

Standard Schnauzer

SEX

MN

AGE

11 years

WEIGHT

40 #

INTERPRETED BY

Remo Lobetti, BVSc,
MMedVet (Med), PhD,
Dipl. ECVIM

IMAGING PERFORMED BY

Dr Paul Kim

HOSPITAL NAME

Ridgefield Park Animal
Hospital

REFERRING VET

Dr Paul Kim

INVOICE

302684

DATE

12/22/21



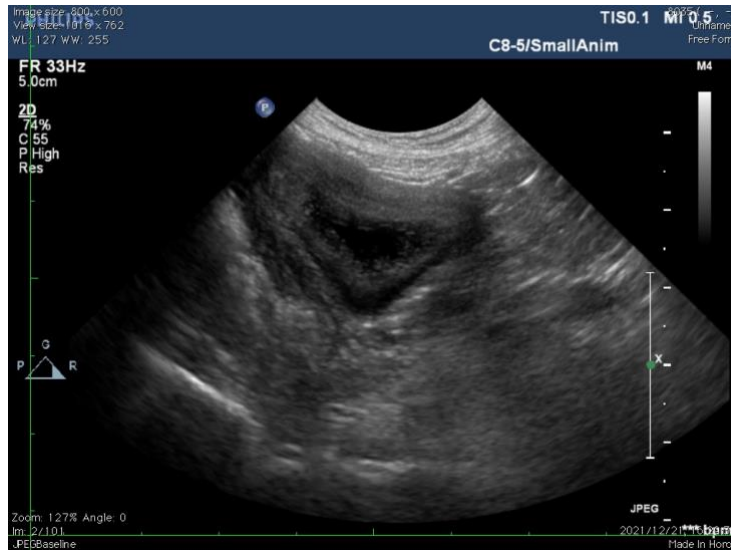

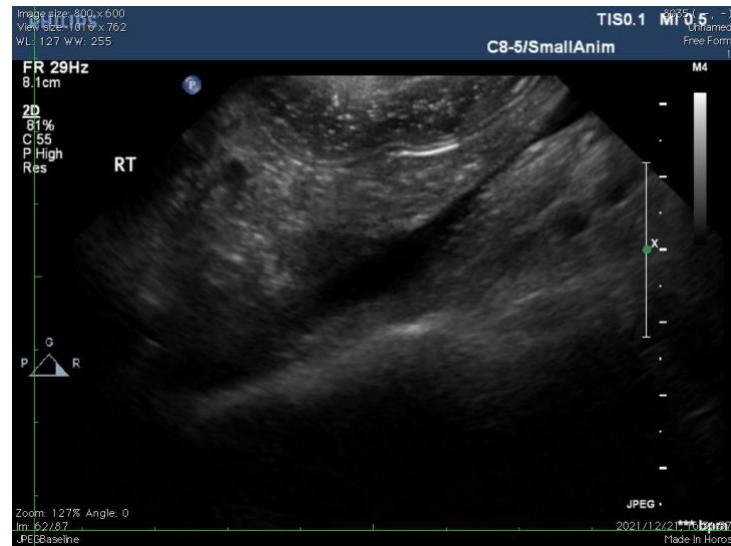

The information and recommendations provided are based on the images presented by the referring veterinarian. No evaluation can be communicated regarding pathology that was not visible in the image/video clips provided.

Thank you for this referral. If the clinical or image interpretation does not parallel your findings or if I can be of any further assistance, please contact me.

Remo Lobetti, BVSc, MMedVet (Med), PhD, Dipl. ECVIM (Internal Medicine)
rlobetti@mweb.co.za